

**PERIODONTALLY ACCELERATED OSTEOGENIC
ORTHODONTICS (PAO)**



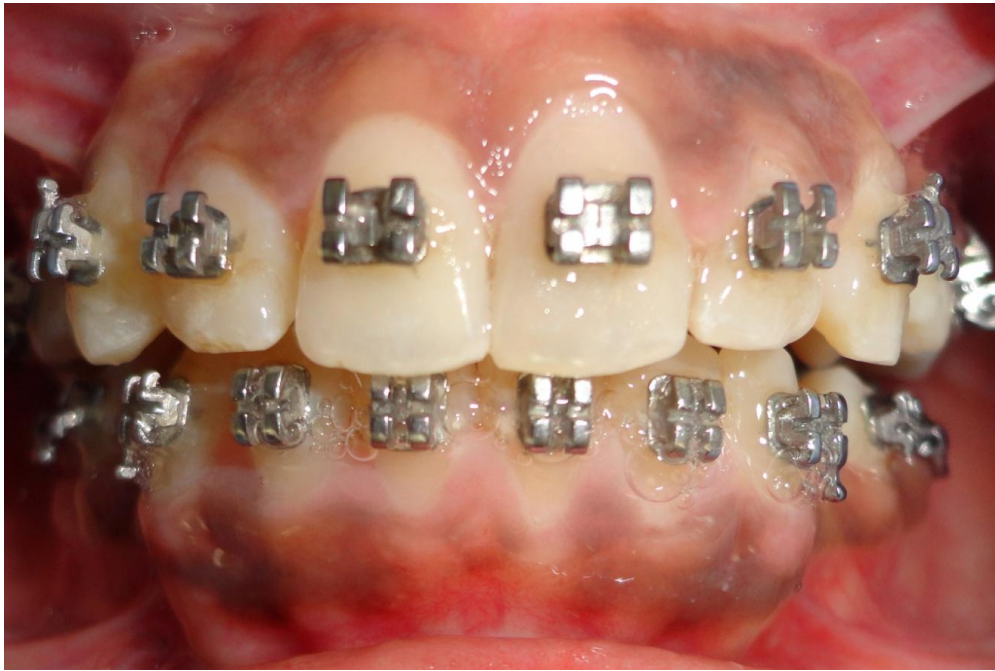

Pre-Operative Frontal view



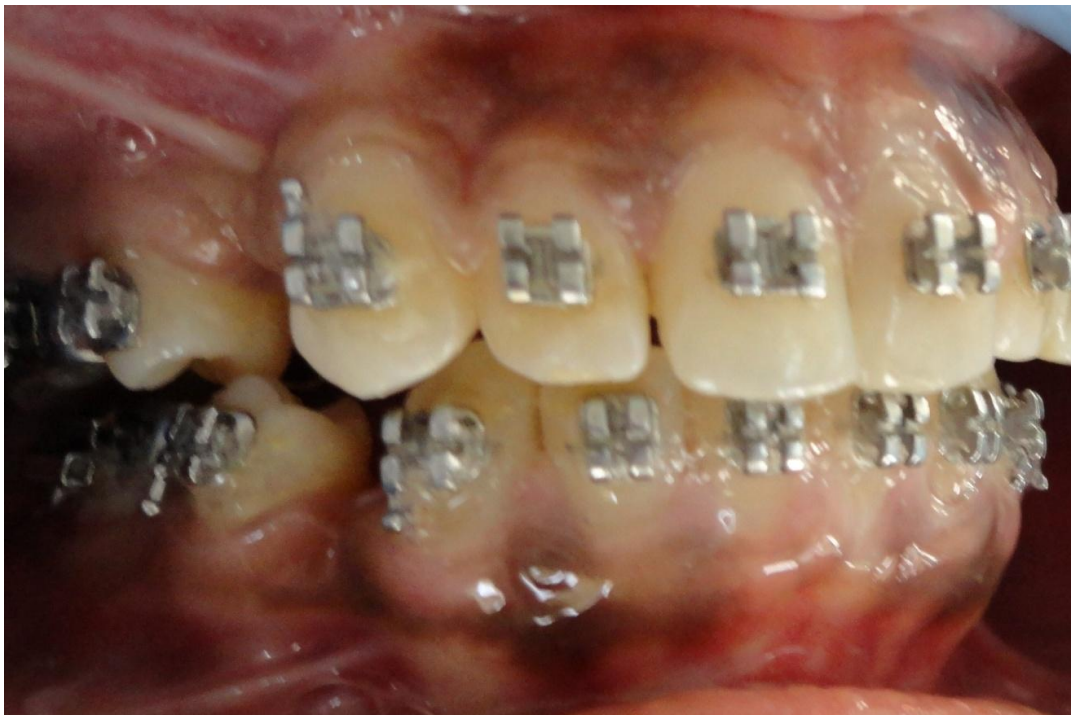

Pre-operative- Right lateral view



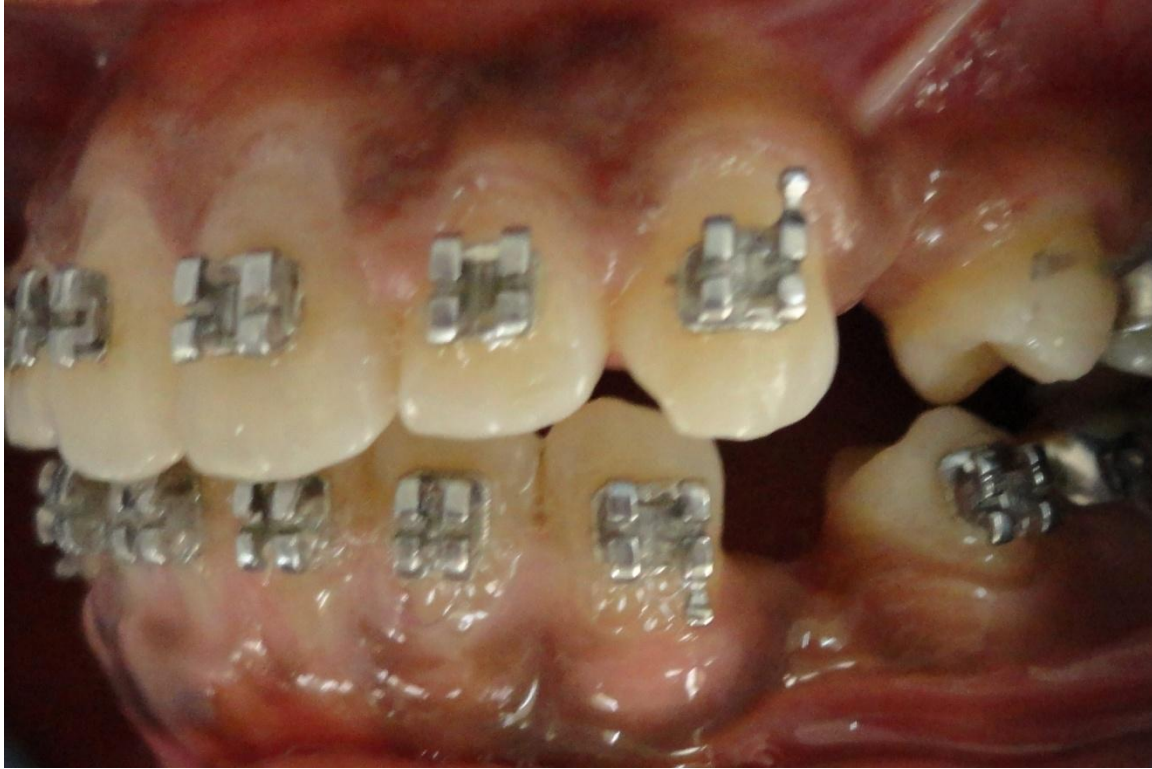

Pre-Operative- Left lateral view



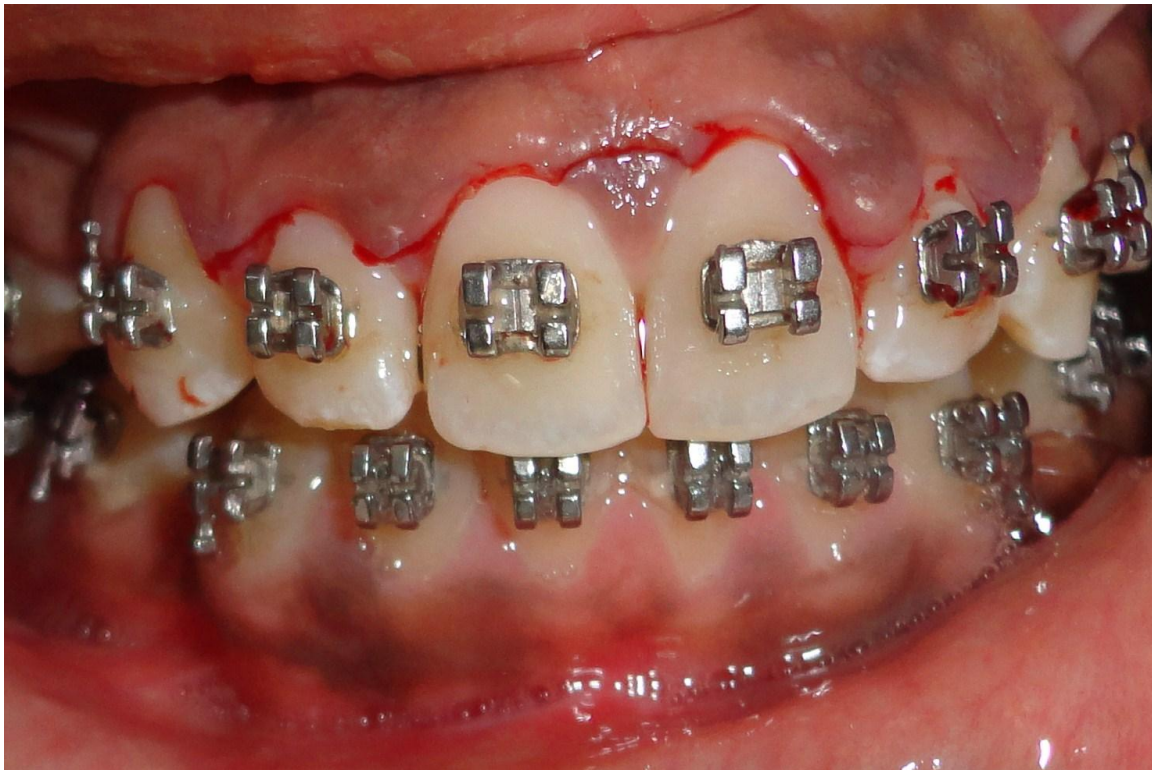

Incisions placed



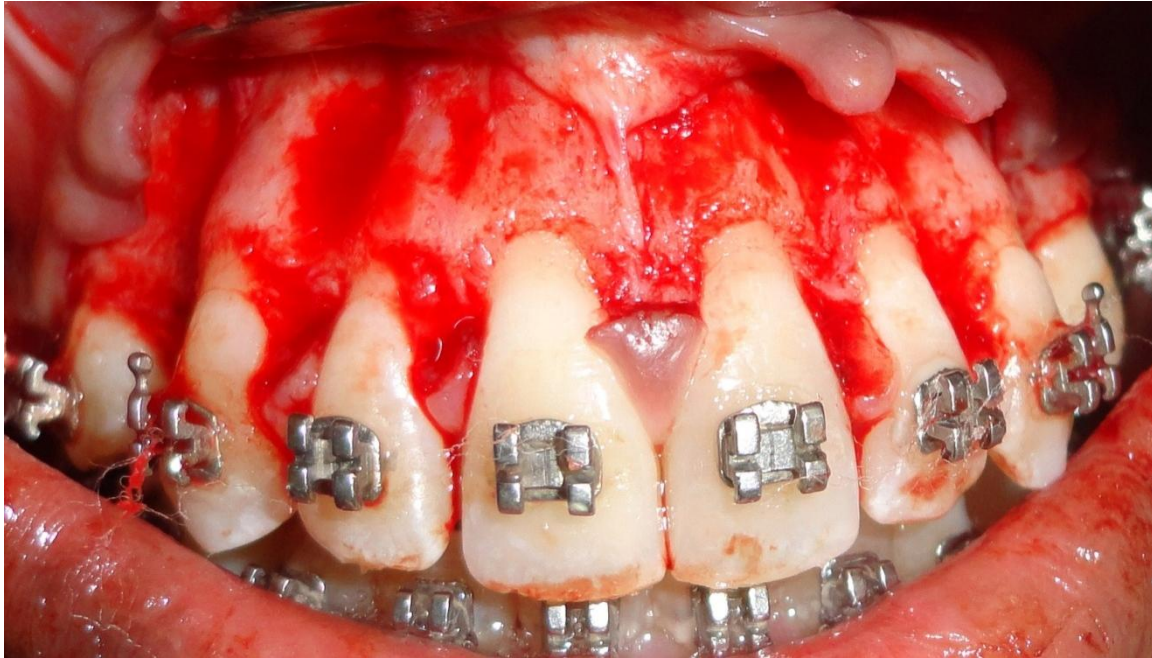

Flap reflection



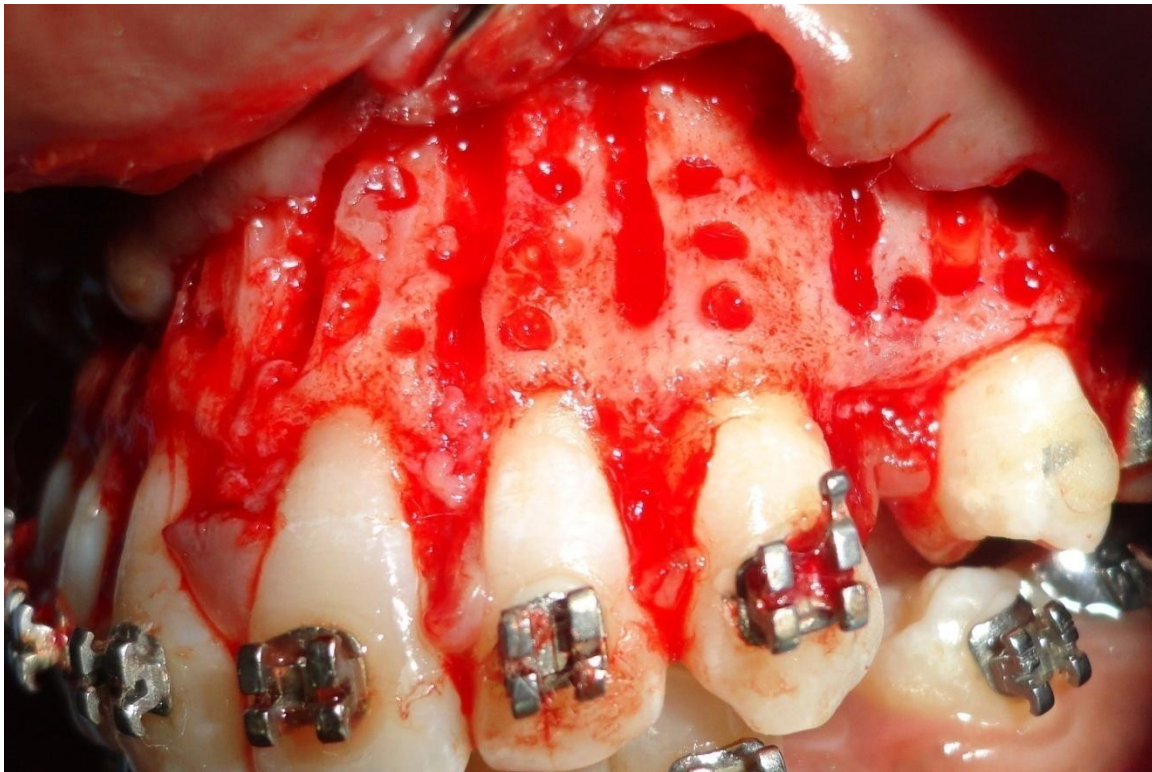

Corticotomy



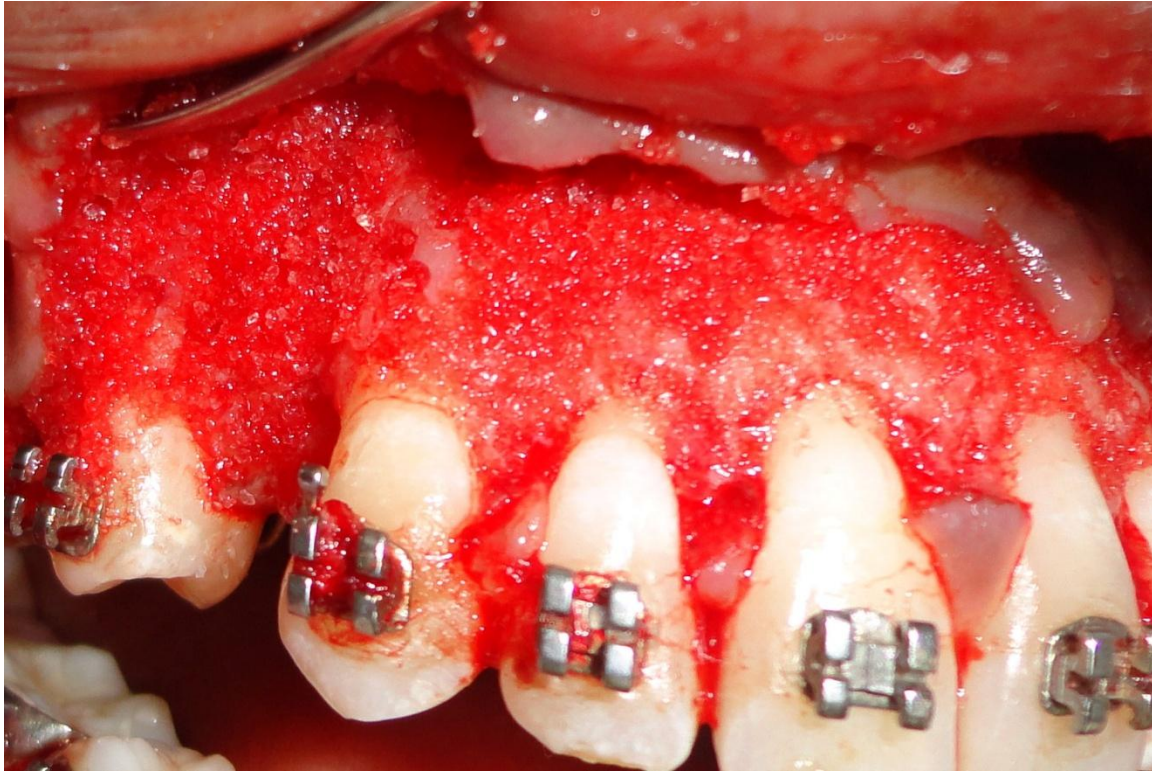

Bone graft placed



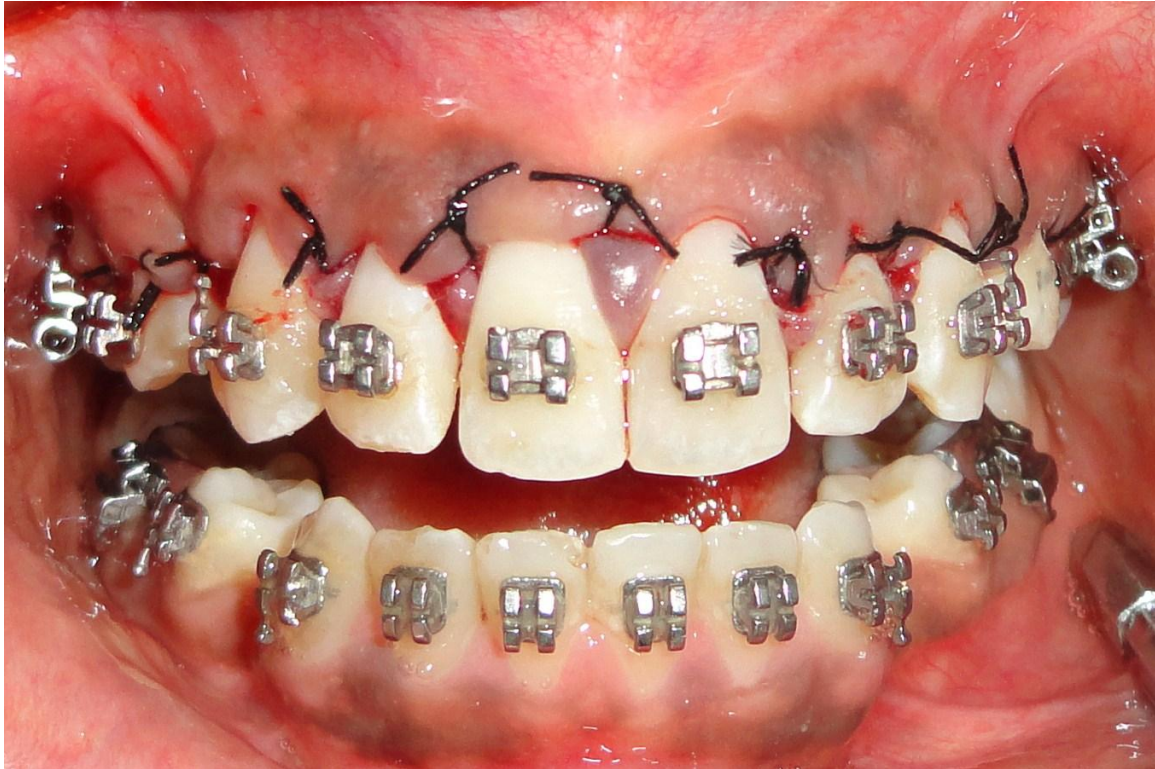

Sutures placed



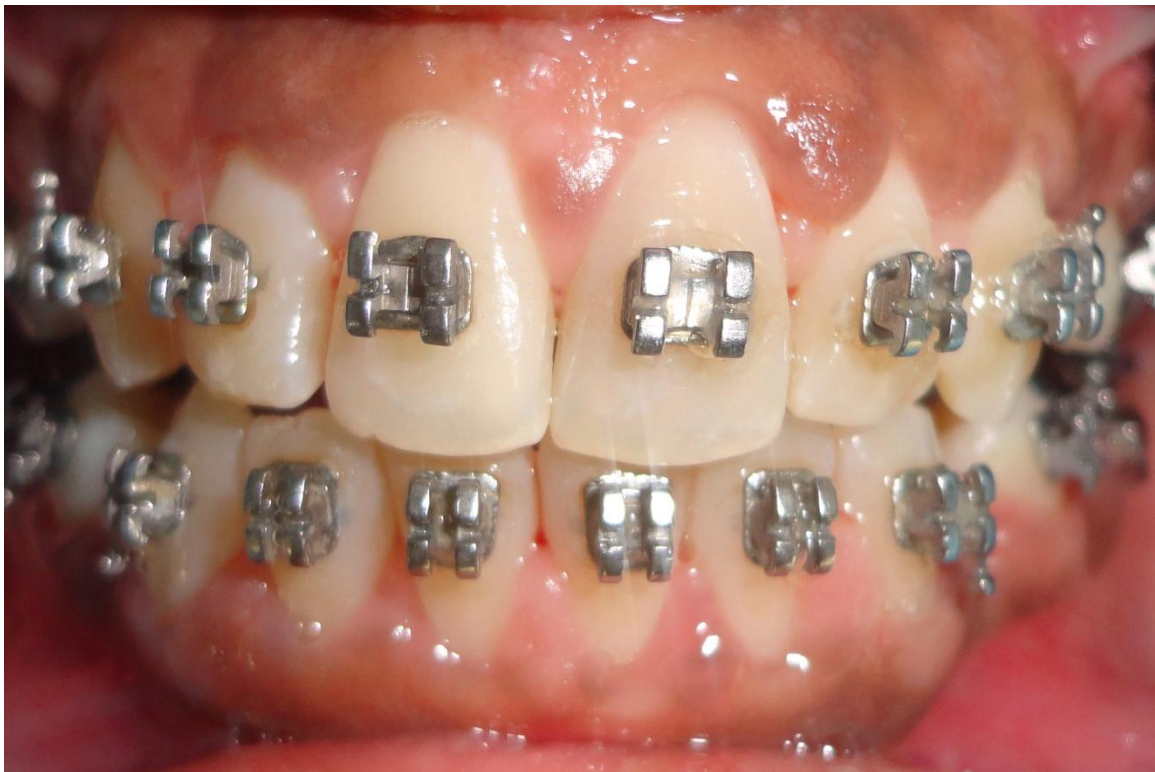

2 weeks post operative- Frontal view



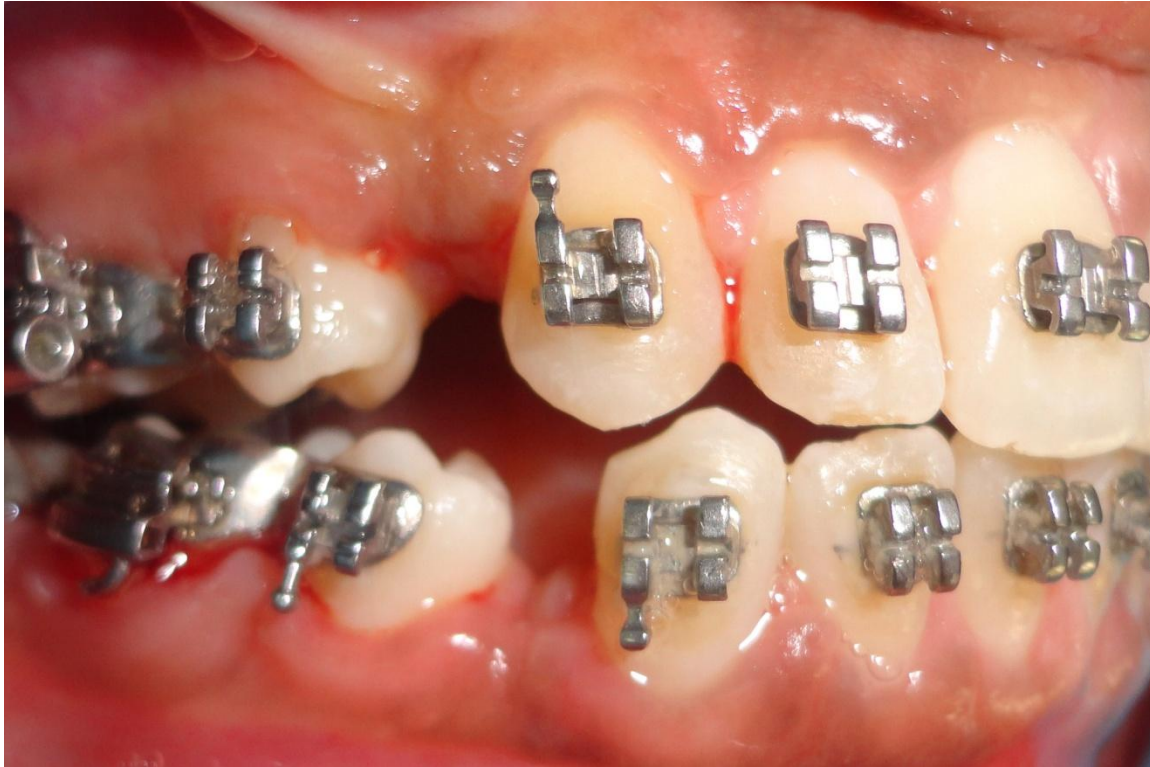

2 weeks post operative- Right lateral view

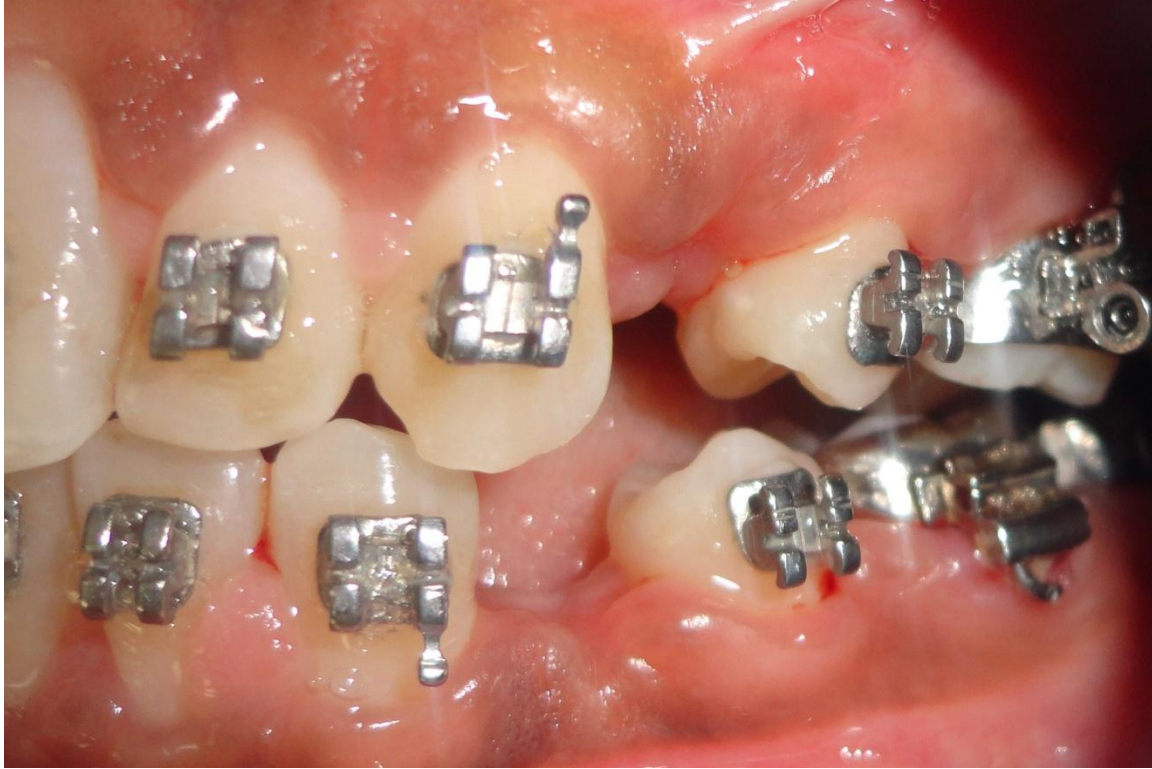

2 weeks post operative- Left lateral view

Root Coverage with Platelet rich Fibrin



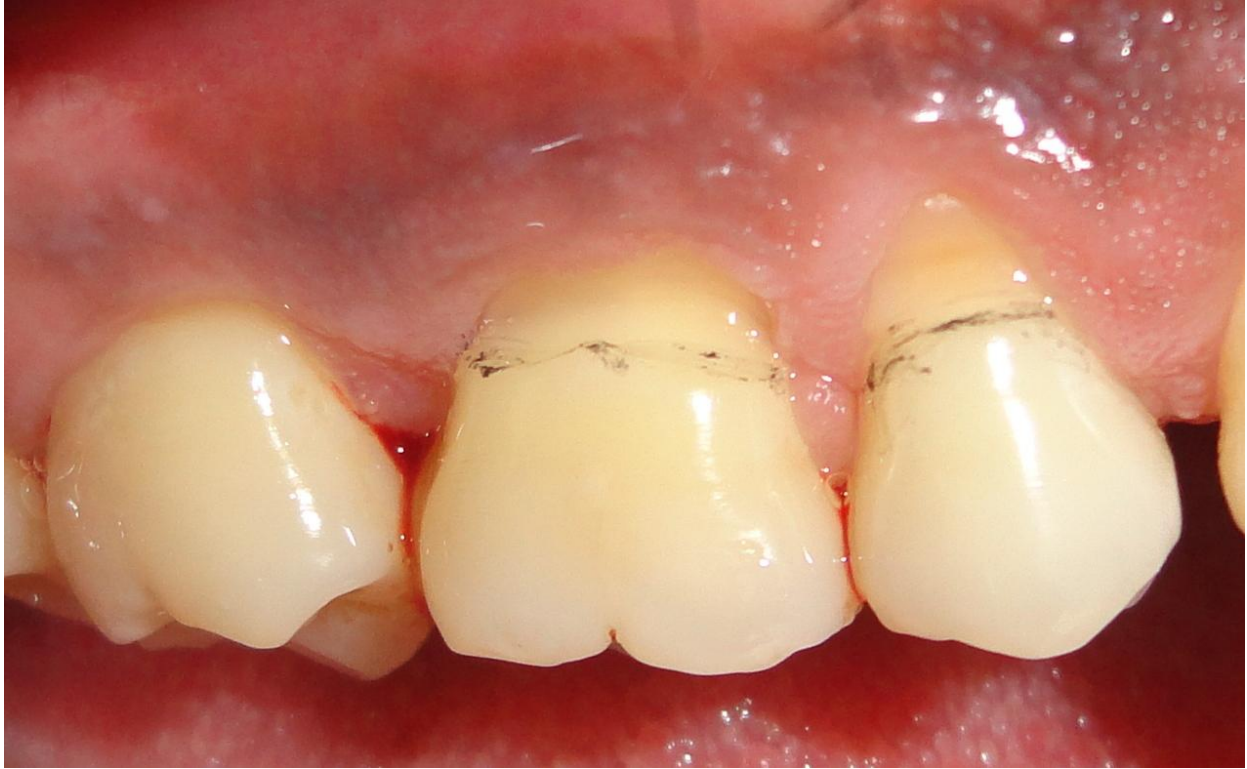

Gingival Recession i.r.t to 15,16



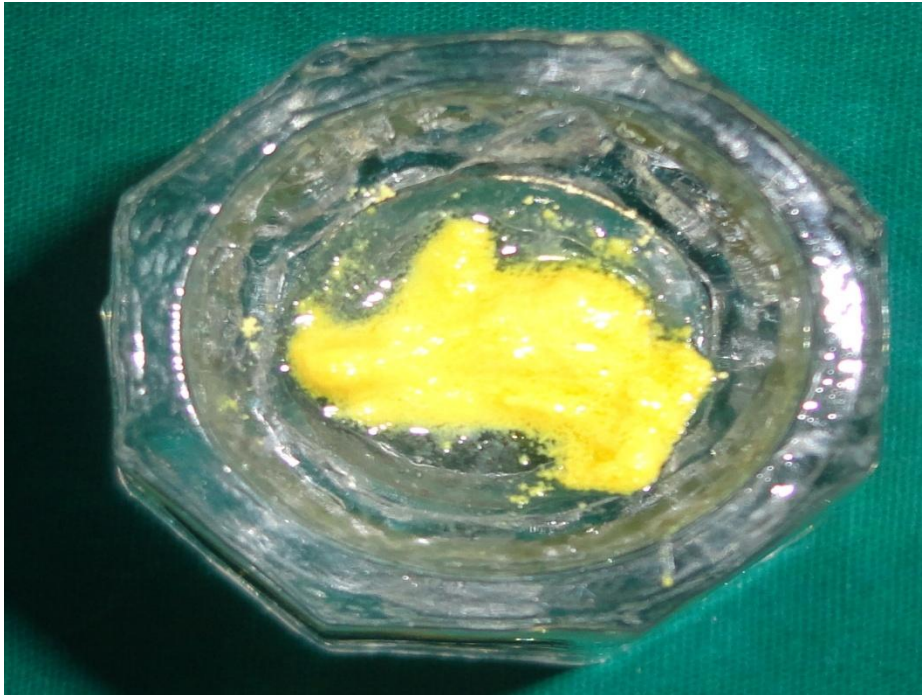

Root biomodification with Tetracycline



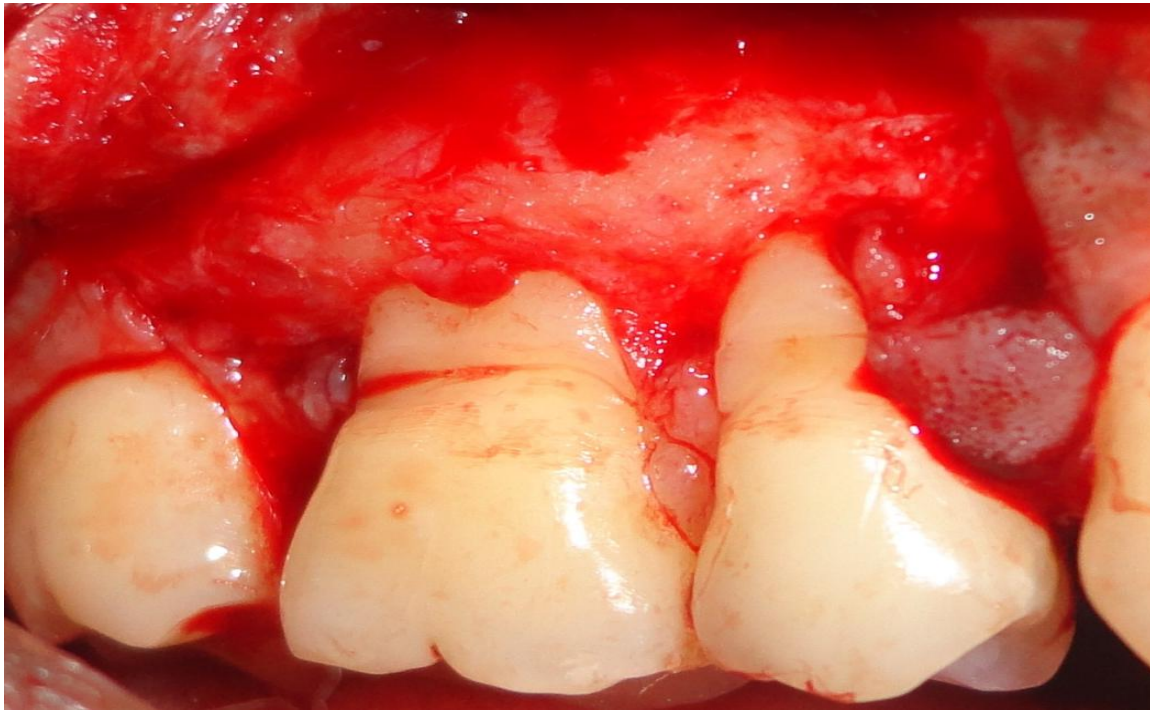

Flap

reflection





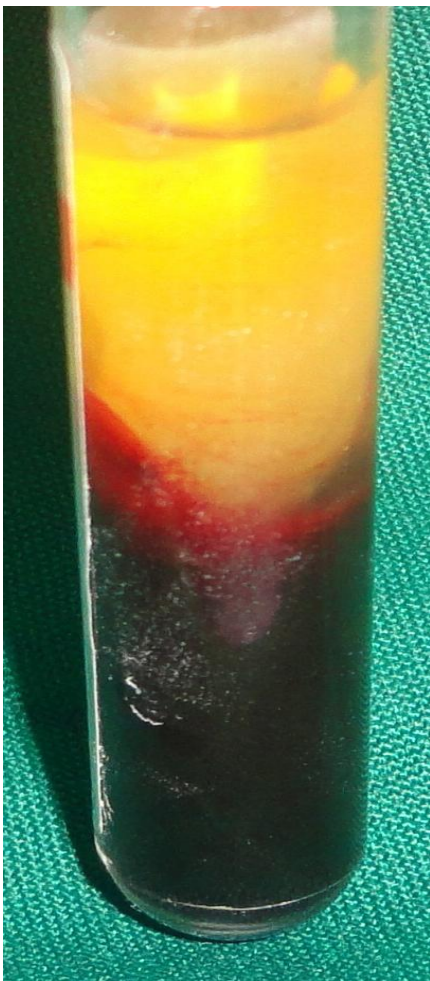

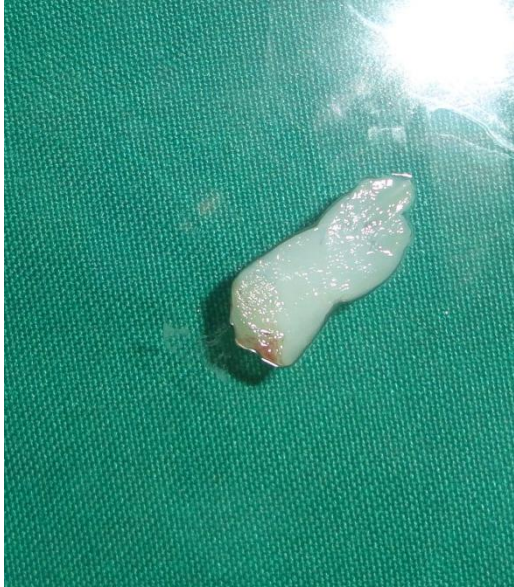

Platelet rich fibrin gel



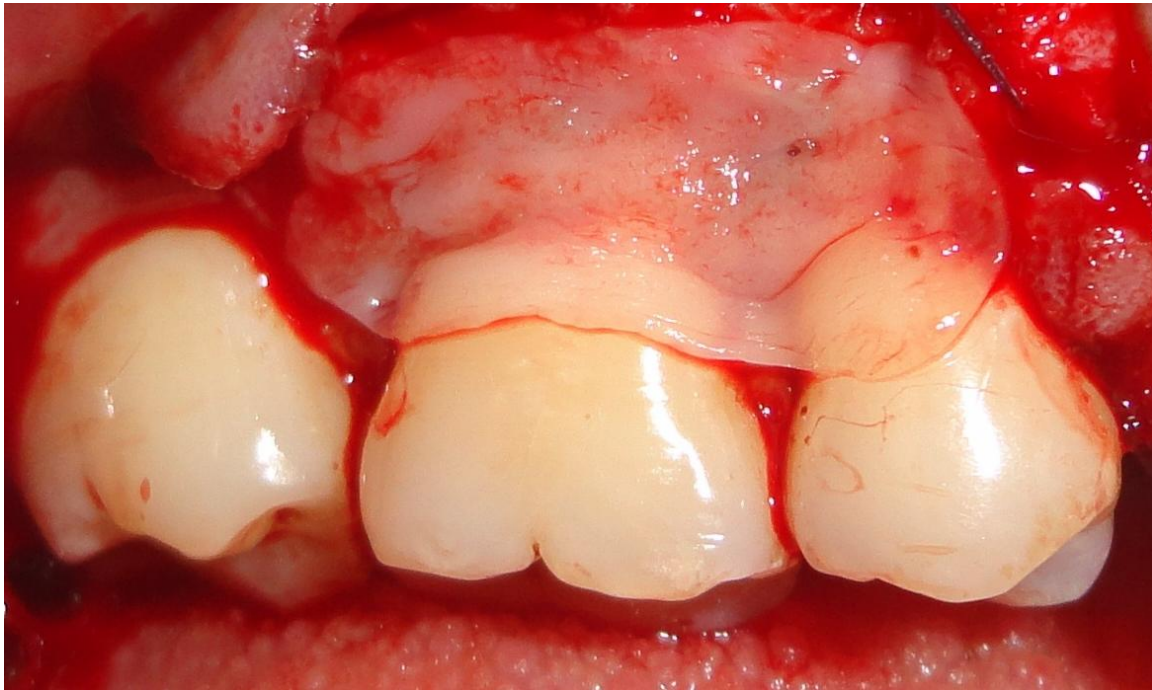

Platelet rich fibrin placed



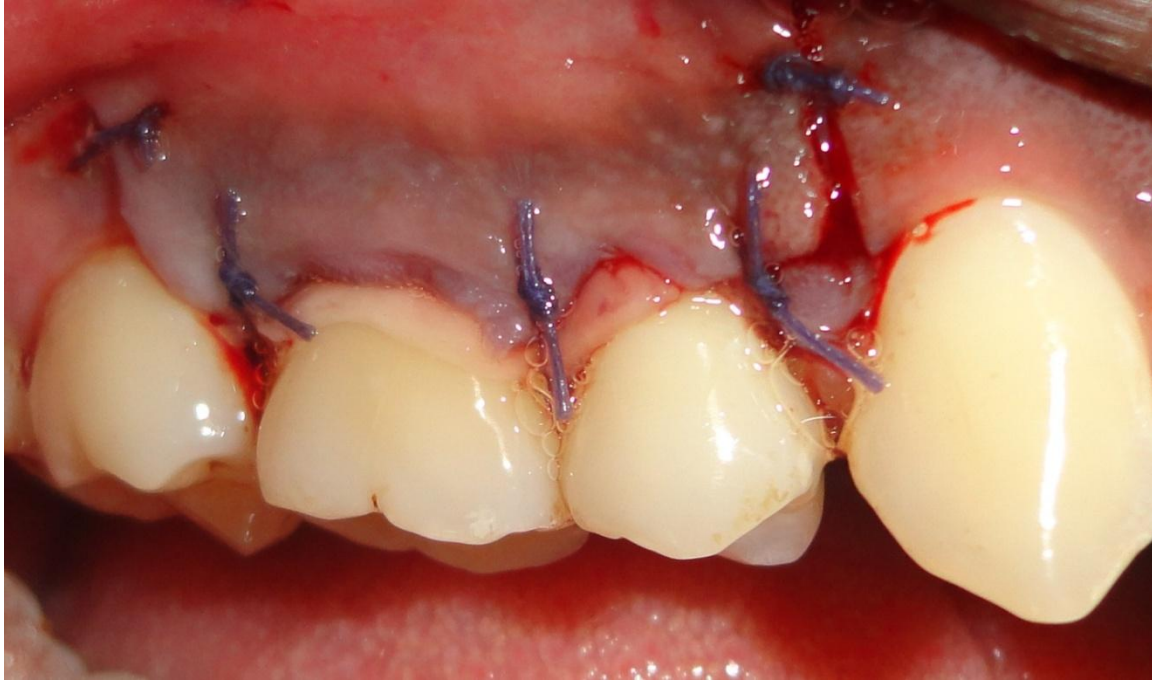

Flap coronally repositioned



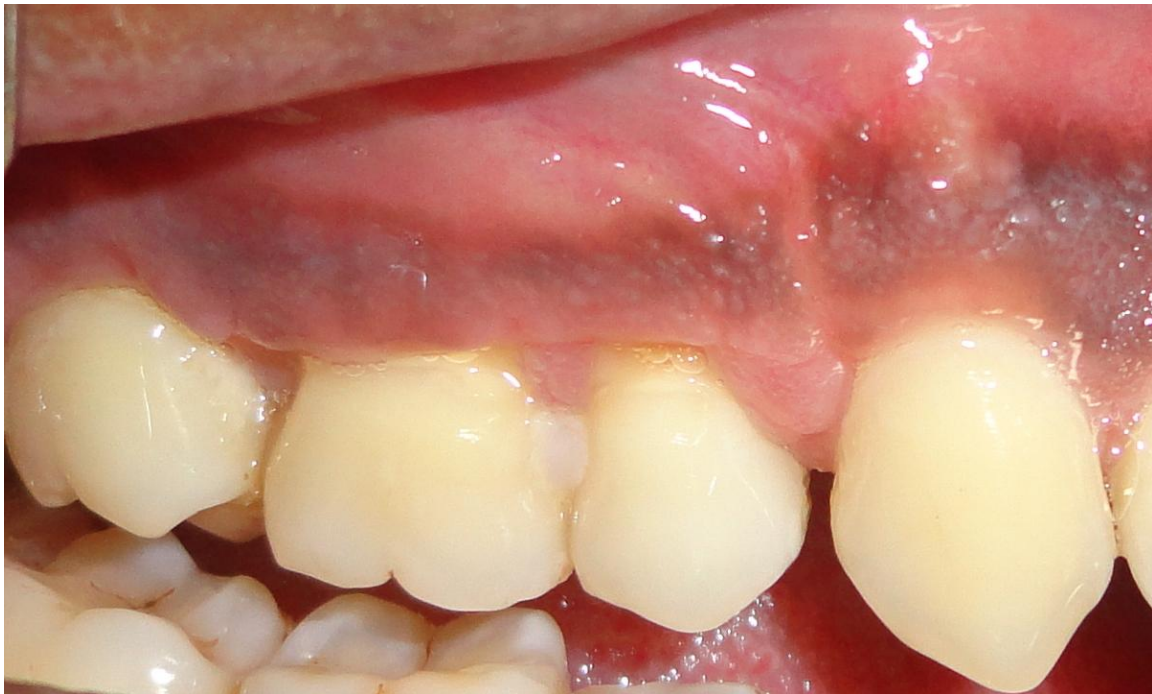

2 months Post operative

OSSEO--IMPLANTATION



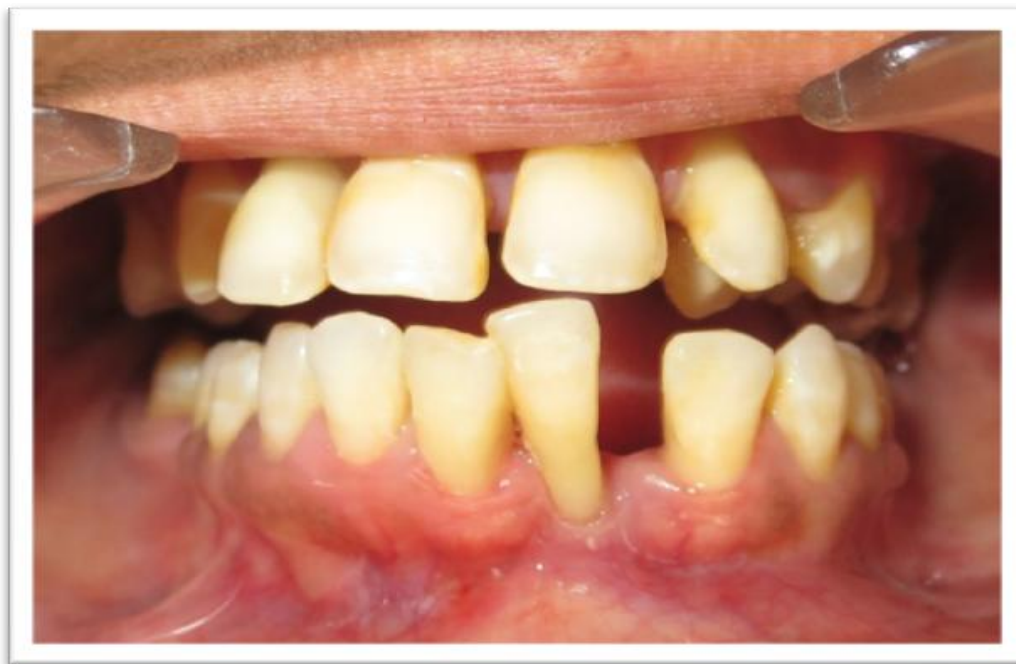

**PRE-OPERATIVE PHOTO SHOWING
MALPOSITIONED 31**



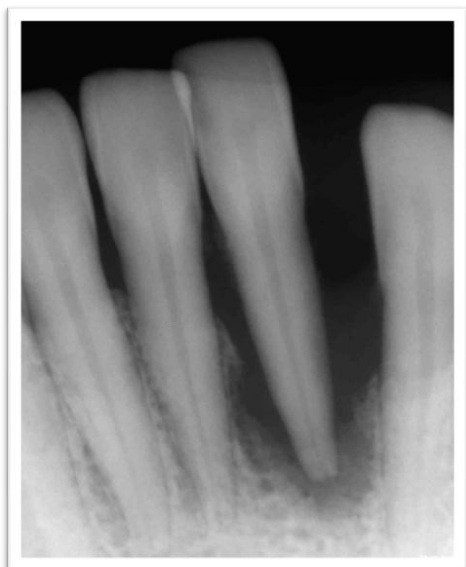

**PRE-OPERATIVE X-RAY SHOWING BONE
LOSS AROUND 31**

EXTRACTED 31



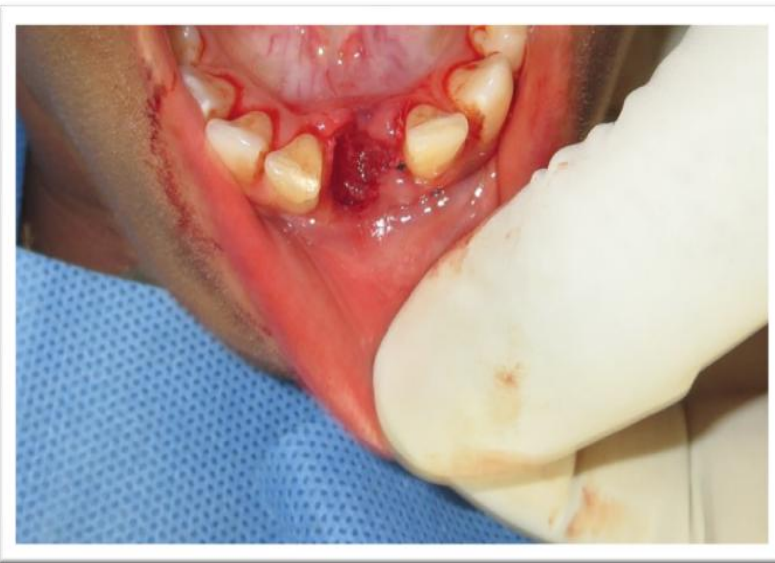

EXTRACTION SOCKET IRT 31

RCT DONE IRT 31



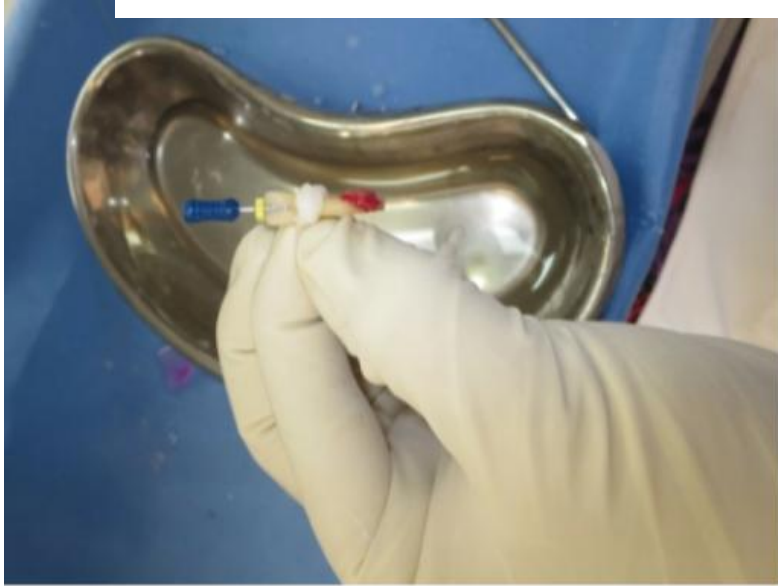

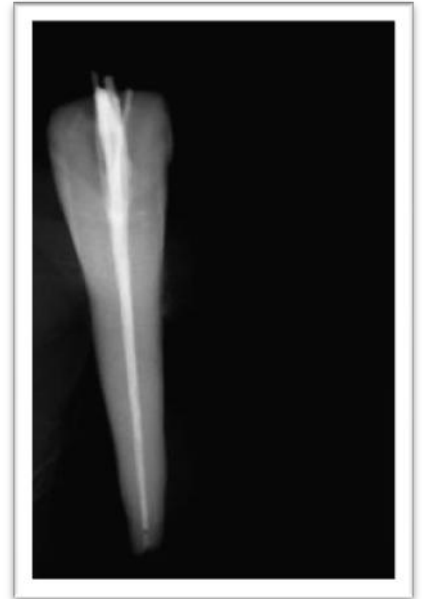

OSTEOTOMY DRILLING OF 5mm DONE IRT 31 AND PARALLELING PIN PLACED



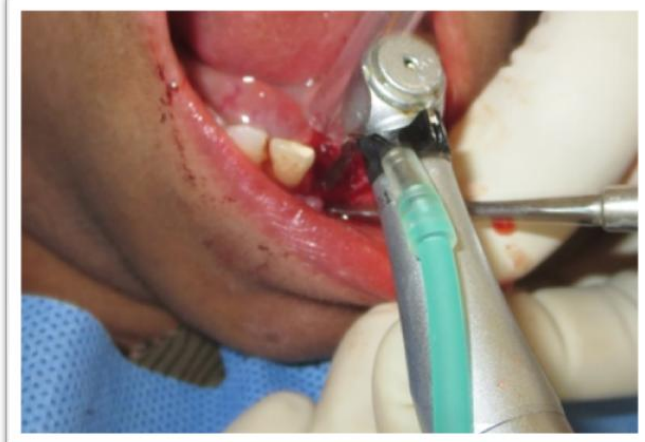

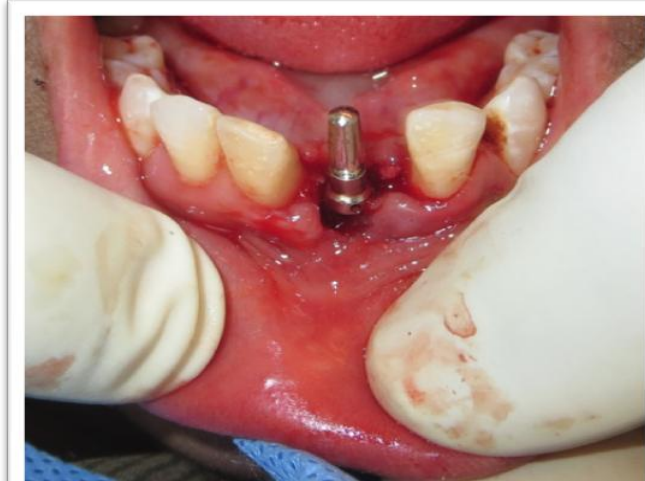

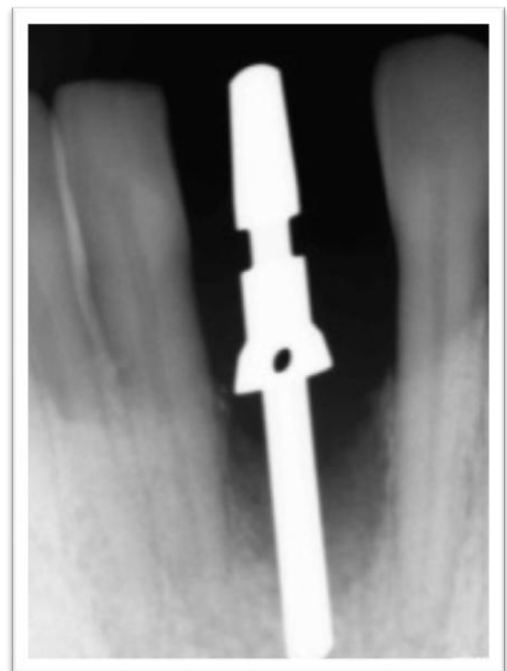

**TOOTH PLACED INTO THE SOCKET AFTER ROOT
CONDITIONING WITH TETRACYCLINE AND FOLLOWED
BY BONE GRAFTING**



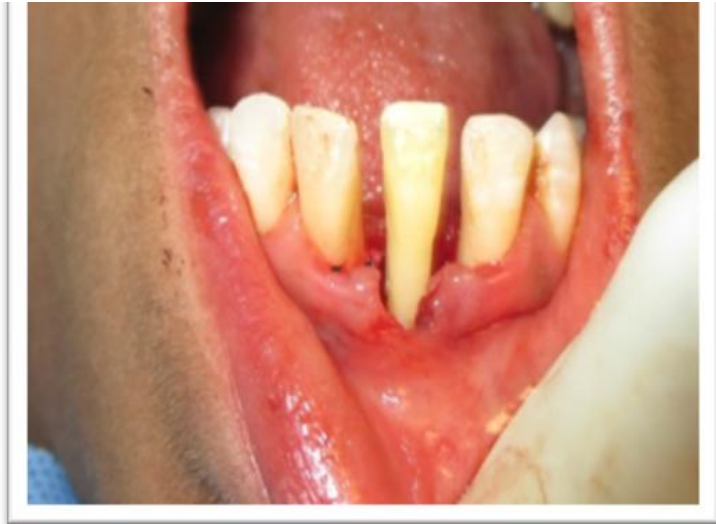

**SUTURING AND SPLINTING DONE FOLLOWED BY
PERIODONTAL PACK PLACEMENT**



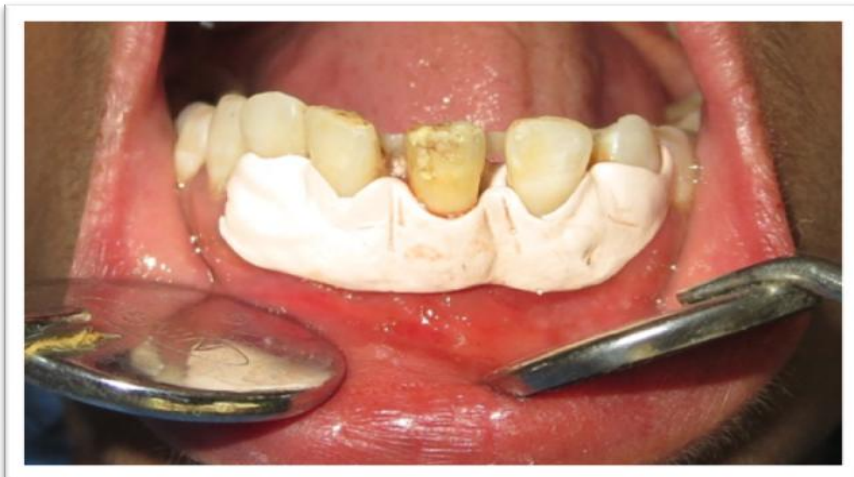

PRE-OPERATIVE RVG



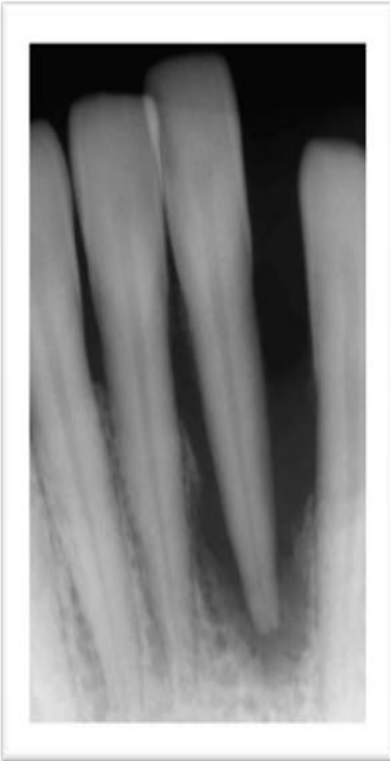

1 WEEK POST OPERATIVE
RVG TAKEN

